## First Time in India A Modified Porstman's Technique of Transcatheter Occlusion of Patent

**Ductus Arteriosus (PDA)** was done by Dr. P. Lal in Sept., 1990 on a 12 years old patient from Maldives. This is an effective and cheap method to close Patent Ductus Arteriosus in children without surgery. Dr. Porstman did the 1<sup>st</sup> Non-Surgical PDA Closure in 1967 and the technique later got modified and the **First Case Of India** with modified technique was performed by Dr. P Lal, rather it was **First Case In Asia**.

## <u>PUBLICATION</u>

Paper Presented and published in Indian Heart Journal (1st Scientific Paper of the Country in 1992 ).

Indian Heart Journal 1992 Nov -Dec; 44(6):411 -3

P. Lal, PT Upasani: Transcatheter PDA Closure with Various Devices – A Comparative

Study (abstract). Indian Heart Journal 50:636, 1998

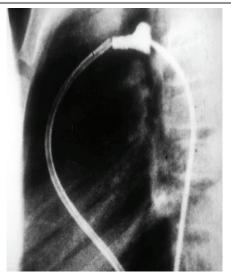

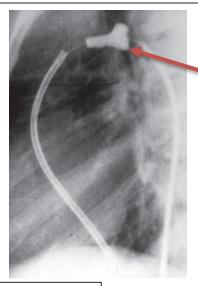

Ivalon Plug fitted in the PDA

## Still Image from Procedure

1<sup>ST</sup> TIME IN INDIA) INDIAN EXPRESS, MADRAS EDITION, OCTOBER 13, 1990.

New procedure
to close heart

Vessel

Local State of the state of the

News Coverage on Procedure